Article

# Atypical dermatophytosis in 12 North American Porcupines (Erethizon dorsatum) from the Northeastern United States 2010-2017

David B. Needle <sup>1</sup>, Robert Gibson <sup>1</sup>, Nicholas A. Hollingshead <sup>2</sup>, Inga F. Sidor <sup>1</sup>, Nicholas J. Marra <sup>2,‡a</sup>, Derek Rothenheber <sup>2,‡b</sup>, Anil J. Thachil <sup>2,‡c</sup>, Bryce Stanhope <sup>2</sup>, Brian A. Stevens <sup>1,‡d</sup>, Julie C. Ellis <sup>3,‡e</sup>, Shelley Spanswick <sup>4</sup>, Maureen Murray <sup>5</sup> and Laura B. Goodman <sup>2,\*</sup>

- New Hampshire Veterinary Diagnostic Laboratory, College of Life Sciences and Agriculture, University of New Hampshire, Durham, NH
- <sup>2</sup> Animal Health Diagnostic Center, Cornell University, Ithaca, NY
- Northeast Wildlife Disease Cooperative, Cummings School of Veterinary Medicine at Tufts University, Grafton, MA
- <sup>4</sup> Center for Wildlife, Cape Neddick, ME
- Wildlife Clinic, Cummings School of Veterinary Medicine at Tufts University, Grafton MA
- #a Current address: Drury University, Springfield, MO
- #b Current address: Indigo Ag, Inc., Boston, MA
- #c Current address: Rollins Animal Disease Diagnostic Laboratory, NC State College of Veterinary Medicine, Raleigh, NC
- #d Current address: Canadian Wildlife Health Cooperative Ontario/Nunavut, Department of Pathobiology, University of Guelph, Guelph, ON N1G 2W1
- #e Current address: Department of Pathobiology, School of Veterinary Medicine, University of Pennsylvania, New Bolton Center, Kennett Sq., PA
- \* Correspondence: laura.goodman@cornell.edu

Abstract. Twelve wild North American Porcupines (Erethizon dorsatum) were diagnosed with dermatopathies while being cared for at two wildlife rehabilitation clinics. Biopsy and necropsy were performed on 7 and 5 animals respectively. Atypical dermatophytosis was diagnosed in all cases. Lesions consisted of diffuse severe epidermal hyperkeratosis and mild hyperplasia, with mild lymphoplasmacytic dermatitis, and no folliculitis. Dermatophytes were noted histologically as hyphae and spores in hair shafts, and follicular and epidermal keratin. *Trichophyton* sp. was grown in 5/6 animals where culture was performed, with molecular diagnosis of Arthroderma benhamiae / Trichophyton mentagrophytes in these 5 cases. Metagenomic analysis of formalin-fixed paraffinembedded tissue samples from 3 cases identified fungi from 17 orders in phyla Basidiomycota and Ascomycota. Alteration of therapy from ketaconazole, which was unsuccessful in 4 of 5 early cases, to terbinafine or nitraconazole lead to resolution of disease and recovery to release in four subsequent animals. In all, 6 animals were euthanized or died due to dermatopathy, no cases resolved spontaneously, and 6 cases resolved with therapy. The work we present demonstrates an atypical lesion and anatomical distribution due to dermatophytosis in a series of free-ranging wild porcupines and successful development of novel techniques for extraction and sequencing nucleic acids from fungus in archival formalin-fixed paraffin-embedded animal tissue.

**Keywords:** dermatophyte; porcupine; *Erethizon*; fungus; metagenomics; fungal genetics; molecular diagnostics.

## 1. Introduction.

The North American Porcupine (*Erethizon* dorsatum), is the second largest rodent in North America, inhabiting forested lands of the continent whose name it bears from Mexico to Canada, and reaching past the tree line in Canada and far into Alaska.[1] The North American porcupine (NAP)

has a lasting effect on the timber of their home range, as routine annual feeding on the bark of the crown of a tree during a potentially decades-long life results in short, stocky trees with irregular low crowns and clumped young shoots emanating at odd angles. The collection of such "witch trees" and the poaching of fruit from orchards was in part the impetus for the systematic hunting of porcupines, including bounties that continued well into the second half of the 20th century in some states.[1] Though slow-moving, near-sighted and not particularly nimble the prodigious physical barrier of porcupines wards off most predators, save mountain lions (*Puma concolor*) and fishers (*Martes pennant*).[1] The survival and prevalence of this animal is all the more impressive when their poor vision and slow pace are combined with their penchant for falling from trees while foraging and sustaining significant musculoskeletal injuries.[1]

Aside from trauma, previously described diseases of porcupines include papillomaviral cutaneous papillomas, fatal toxoplasmosis, portal and hepatic schistosomiasis due to *S. douthitti*, *Frenkelia* sp. encephalitis, hepatic *Capillaria hepatica* infection, orchitis with intralesional *Histoplasma*-like organisms, hepatic lipidosis, encephalitis from *Baylisascaris procyonis*, and quill dissemination and sepsis due to fetal death with a concurrent choriocarcinoma.[2,3,12,4–11] There is also a report of a family of NAP housed in a zoological collection in Japan with *Arthroderma benhamiae* infection, as well as recent description of diagnosis and successful medical treatment of *Microsporum gypseum* infection in a single zoo-housed NAP in Kansas.[13,14] While these two reports demonstrate the possibility of NAP in zoos having dermatophyte infections, to our knowledge, there is no report of such infections in a wild NAP. The purpose of this study is to describe a novel presentation of dermatophytosis in twelve wild NAP from Massachusetts and Maine occurring from 2010-2017. In addition to fungal culture, the initial development of clinical fungal metagenomic sequencing of fixed samples is presented in order to facilitate further characterization of archived cases for future epidemiologic and clinical investigations.

## 2. Materials and Methods

<u>Cases</u>: Eleven animals presented to the Center for Wildlife (Cape Neddick, ME) and one animal presented to the wildlife clinic at the Cummings School for Veterinary Medicine at Tufts University (North Grafton, MA). Clinical signs at admission included dermatopathy that was considered consistent with mange. Formalin-fixed tissue sections were sent to the biopsy service at the New Hampshire Veterinary Diagnostic Laboratory (NHVDL) in all cases, with plucked hairs submitted to the section of microbiology at the NHVDL for culture in six cases.

<u>Histopathology</u>: Tissues were received fixed in 10% neutral buffered formalin, and then trimmed, processed, embedded in paraffin, sectioned at 5  $\mu$ m thickness, mounted on charged slides, and stained routinely with hematoxylin and eosin. Serial sections were stained routinely with periodic acid-Schiff, or Gomori methenamine silver staining to highlight fungal organisms.

<u>Gross pathology</u>: Five animals (1, 2, 3, 6, and 8) were submitted for full necropsy. Animals were routinely dissected and representative tissue sections were fixed in 10% neutral buffered formalin, and processed as described for histopathology. Additional tissue samples were frozen fresh at -20°C.

<u>Culture</u>: Tissue was submitted to the section of microbiology at the New Hampshire Veterinary Diagnostic Laboratory for culture in 6 cases (3, 8, 9, 10, 11, and 12). Samples included quills, hair, and small skin biopsies. Samples were set up for standard fungal cultures using Sabouraud Dextrose Agar and Dermatophyte Test Media. Macroscopic and microscopic assessments were made through a minimum of two weeks. Microscopic preparations were stained using Lacto Phenol Cotton Blue.

Molecular testing: Culture slants from cases 3 and 8-12 and scrolls of formalin-fixed paraffinembedded tissue (FFPE) from cases 5-7 were submitted to the Cornell Animal Health Diagnostic Center for genetic analysis. Samples were extracted using the DNeasy Plant Mini kit for cultures (Qiagen) or the Recover All kit for FFPE (Thermo-Fisher). The D1-D2 region of the large subunit RNA gene was amplified by PCR, purified, and sequenced for speciation. Primers NL1 (5'-GCATATCAATAAGCGGAGGAAAAG-3') and NL4 (5'-GGTCCGTGTTTCAAGACGG-3') were used for amplification.[15] An additional primer (Seq-NL1-ATCAATAAGCGGAGGAAAAG) was used for Sanger sequencing on cases 6 and 8-12. Metagenomic sequencing using the same amplicons

was performed on cases 5-7, 10, and 12. ITS metagenomic sequencing was additionally performed using primers CTTGGTCATTTAGAGGAAGTAA and GCTGCGTTC TTCATCGATGC on FFPE samples from cases 1 and 7 and cultures from cases 9 and 11. Library preparations for metagenomic sequencing were performed using the Nextera XT library preparation kit and sequenced using MiSeq 2 x 250 bp chemistry (Illumina).

Bioinformatics analyses: Reads from Sanger sequencing were quality trimmed and blasted against the nt database using blastn[16] to obtain the top 3 blast hits at an e-value of ≤ 1e-6. Reads from MiSeq sequencing were demultiplexed into individual libraries for each case. Subsequently, adapter, barcode, and amplification primers (NL1 and NL4) were trimmed from each library along with low quality sequences using cutadapt (v. 1.15) under default settings for filtering and trimming with the exception that the -O overlap setting was adjusted to (-O 5) so that any read with a match to the adapter sequences that had a match of 5 or more bp was trimmed.[17] After adapter trimming, each library was separately assembled with the program SPAdes (v. 3.11.1) using the options for assembling paired end libraries.[18] As a quality control step we then mapped the input reads from the SPAdes assembly to the SPAdes contigs using the program RSEM (v. 1.2.29)[19], which utilized Bowtie2 (v. 2.3.4)[20] as a short read mapper. We retained all contigs that had 15 or more reads from this analysis and that were between 400 and 700 bp (the expected amplicon size is approximately 600 bp) to remove possible bioinformatic artifacts and contaminating sequences. All contigs that met these criteria were then blasted as described above for Sanger sequences.[16] Any contigs that had hits to a fungal species were retained and the number of reads from the RSEM output for retained contigs were recorded and summed with the number of reads from all contigs that hit identical fungal species to get a proxy for the prevalence of each fungal species in the sample (i.e. higher read abundance indicates more copies of DNA of the species in the sample which indicates higher prevalence). The data from metagenomic sequencing are available in NCBI BioProject: PRJNA556991.

## 3. Results:

201

2

Deerfield, NH

4

Table 1 summarizes the origin of the animals, signalment, clinical treatment, and case outcome for each animal. Table 2 summarizes the culture, molecular diagnostic and other pathological findings (when applicable) for each of the 12 porcupines in this study.

animal yea location found / Signalme outcome (died / euth / **Treatments** origin released) # r nt Ketaconazole 20mg/kg SID 19days; Baytril 5 mg/kg BID 3 day; Gentak oint. BID-201 Kittery Point, ME TID 21 days; died Juv M 0 Vetropolycin BID 3days; Optimmune ointment SID 1 day Ketaconazole 20mg/kg & 30mg/kg SID (dosage was 201 2 Kennebunk, ME Juv M increased); euthanized Sulfatrim 30mg/kg BID 10 days; Gentacin ointment SID 7 days Ketaconazole 201 3 Eliot, ME Ad M 20mg/kg at least 4 died 1 weeks

<1y F

data not available

euthanized

Table 1. Case descriptions.

5	201 3	Huntington, MA	Ad F	Ketaconazole 15mg/kg SID	released
6	201 5	Rockingham County, NH	Juv M	Ketaconazole 30mg/kg SID; Ivermectin 0.2 mg/kg SQ	euthanized
7	201 6	Barrington, NH	M	data not available	released
8	201 7	North Berwick, ME	Ad M	data not available	euthanized
9	201 7	Wells, ME	Ad M	data not available	released
10	201 7	Sandbornville, NH	Ad F	ivermectin SQ; terbinafine125mg/ ml; 30mg/kg	released
11	201 7	Turner, ME	Ad M	data not available	released
12	201 7	York, ME	Ad M	nitraconazole 200 mg PO BID 14 d; Terbinafine 100 mg PO SID 32 d	released

**Table 2.** Summary of diagnostic testing performed.

anima	Culture	Molecular diagnostics	Additional necropsy
I #	morphology	(Specimen tested – result)	findings
1	not performed	ffpe – primarily <i>Arthroderma benhamiae</i>	Fibrinonecrotizing     neutrophilic     pneumonia; 2. Chronic     cerebrocortical     necrosis (suspected     infarct); 3. Hepatic and     esophageal subacute     fibrinoid phlebitis; 4.     Marked intestinal     cestodiasis; 5. Marked     colonic nematodiasis
2	not performed	ffpe – poor DNA yield/ no amplification	Subacute     lymphohistiocytic     interstitial myocarditis;     2) Eosinophilic and         neutrophilic     bronchopneumonia; 3)     Marked intestinal     cestodiasis
3	Trichophyton	cult – <i>Arthroderma benhamiae</i>	1) Incisor overgrowth & marked molar wear; 2) Skeletal myofiber atrophy; 3) Rib fractures; 4) Marked intestinal cestodiasis; 5) Moderate colonic nematodiasis; 6) Subacute lymphohistiocytic myocarditis; 7) Thalamic gliosis and sclerosis with minimal encephalitis
4	not performed	ffpe – poor DNA yield/ no amplification	n/a – biopsy only
5	not performed	ffpe – primarily Resinicium furfuraceum	n/a – biopsy only
6	DTM +	ffpe – primarily <i>Puccinia coronata</i>	1) Granulomatous peritonitis with abdominal perforation, intestinal entrapment and rupture (presumptive trauma); 2) Moderate intestinal

			cestodiasis; 3) Moderate colonic
			nematodiasis; 4)
			Chronic cerebrocortical
			astrogliosis and
			microgliosis; 5)
			Subacute
			hepatocellular necrosis
			(presumptive larval
			migration)
7	not performed	ffpe – primarily <i>Trichophyton</i> sp. (28S), <i>Arthroderma</i>	n/a – biopsy only
'	not penomieu	benhamiae (ITS)	11/a – biopsy offiy
	Trichophyton	cult – <i>Arthroderma benhamiae</i>	1) Chronic
			granulomatous and
			eosinophilic capsular
8			splenitis ; 2) Marked
			intestinal cestodiasis;
			<ol><li>Marked colonic</li></ol>
			nematodiasis
0	Trichanhutan	cult – Arthroderma benhamiae	n/a – biopsy & culture
9	Trichophyton		only
10	Mixed	cult – mixed	n/a – biopsy & culture
10	IVIIXEU	primarily Scopulariopsis candida	only
11	Trichophyton	cult – Arthroderma benhamiae	n/a – biopsy & culture
11			only
12	Trichophyton	cult – <i>Arthroderma benhamiae</i>	n/a – biopsy & culture
IΖ			only

<u>Cases</u>: All twelve animals were wild, with 7 collected in Maine, 4 from New Hampshire, and 1 from Massachusetts (Fig 1; Table 1). As could be best surmised by the rehabilitation facility staff, 6 animals were juveniles and 6 were adults; 9 were male, 2 were female, and 1 had no sex indicated. All cases had clinically evident, gross lesions of hyperkeratosis that was suspected to be mange at initial presentation to the rehabilitation clinic. The clinically described lesions were highlighted by hyperkeratosis and had a wide anatomic distribution. Initial treatment varied depending on clinical diagnosis (prior to culture and biopsy) and is summarized in Table 1.

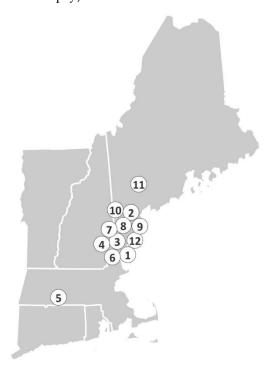

**Figure 1.** Geographic distribution of cases of dermatophytosis in 12 wild NAP in New England. Numbers correspond to case numbers assigned in Table 1.

<u>Gross pathology</u>: The most striking finding in all animals was marked, multifocal to diffuse, hyperkeratosis and crusting of quilled skin on the dorsum, extending from the face to the tail and onto proximal aspect of the limbs (Fig 2). Hyperkeratotic crusts were up to 5 mm thick in many regions (Fig 2). There was also patchy hair loss on the ventrum, with mild, patchy, yellow crusting of the skin surface.



**Figure 2.** Dermatophytosis in an NAP, animal 8. Gross lesions characterized by severe hyperkeratosis that is readily visible covering the skin on its natural surface appearing as thick white flaking crusts (top picture); on cut section the hyperkeratosis is arranged in a thick, diffuse mat of overlapping sheets, measuring up to 5 mm thick.

Aside from the lesions of dermatophytosis marked intestinal cestodiasis was noted in 5/5 animals that underwent necropsy; colonic nematodiasis was noted in 4/5; chronic dental malocclusion in 2/5; and chronic rib fractures in 1/5 animals (Table 2).

Histopathology: Initial diagnosis was made on biopsies submitted to the New Hampshire Veterinary Diagnostic Laboratory for 11/12 animals in the series, with the twelfth animal submitted for necropsy without prior biopsy. The common features of the lesions include a minimal lymphoplasmacytic infiltrate around the superficial dermal vasculature, moderate to occasionally severe epidermal and follicular epithelial hyperplasia, and moderate to severe epidermal and follicular orthokeratotic hyperkeratosis (Fig 3). The epidermal hyperplasia consisted of acanthosis and variable hypergranulosis. There were few to myriad round to oval, 2-6  $\mu$ m diameter fungal arthrospores colonizing superficial and intrafollicular keratin, the cortices of hair shafts, and in some animals, quills (Fig 3). There were also small to moderate numbers of slender (4-7  $\mu$ m diameter), undulating, frequently septate, and rarely branching hyphae and arthrospores surrounding some affected follicles and invading the cortices of some hair shafts. The fungal organisms were highlighted by periodic acid-Schiff (Fig 3) and Gomori methenamine silver staining. There were few occasions of pigmentary incontinence.

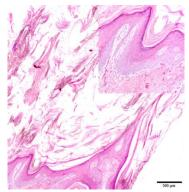

**Figure 3.** Dermatophytosis in an NAP, animal 8; hematoxylin and eosin. Marked hyperkeratosis extending from the epidermal surface outwards, with moderate underlying epidermal hyperplasia. The inset shows minimal / negligible inflammation in the dermis.

Additional findings on histopathology included chronic cerebrocortical necrosis in 3/5 animals undergoing necropsy; pneumonia in 2/5 porcupines; subacute to chronic lymphohistiocytic myocarditis in 2/5. Single instances of fibrinonecrotizing phlebitis of liver and esophagus, necrotizing granulomatous peritonitis and cellulitis with intestinal incarceration, hepatitis (presumptive larval), and chronic granulomatous eosinophilic capsular splenitis were also noted.

<u>Culture</u>: The six specimens submitted for culture produced a positive color change on Dermatophyte Test Medium (DTM) and grew white molds that were macroscopically consistent with a dermatophyte (Fig 4). In five of these cases (3, 8, 9, 11, and 12) pure cultures were grown with microscopic morphology that included microconidia and macroconidia consistent with Trichophyton species. (Fig 5 and Table 1). The culture in case 10 was mixed and pure subcultures could not be attained.

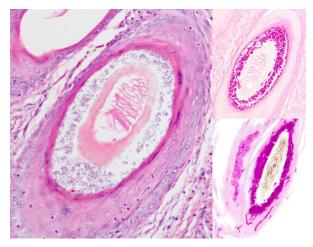

**Figure 4.** Dermatophytosis in an NAP, animal 8, HE left (larger) image and periodic acid-Schiff highlighting the fungal organisms in both of the insets images on the right. The dermatophyte herein characterized by round to oval, 2-6  $\mu$ m diameter fungal arthrospores colonizing the cortices of hair shafts notable on HE staining (large figure, left side). The two smaller figures show bright pink periodic acid-Schiff (PAS) staining of the arthrospores (top right), as well as slender, 4-7  $\mu$ m diameter, undulating, frequently septate, and rarely branching hyphae in the follicular keratin (bottom right figure).

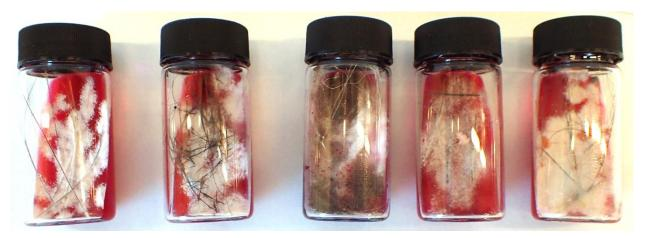

**Figure 5.** Dermatophytosis in an NAP, 5 cultures in Dermatophyte Test Medium. From left to right cases 8-12. The medium contains a phenol red pH indicator for species producing alkaline metabolites (*Epidermophyton, Microsporum,* and *Trichophyton* spp.). All cultures characterized by white fungal colonies, with powdery surfaces. Case 10 (central) is mixed and characterized by heavy grey-green mold that displaces the white powdery dermatophytes to the periphery.

<u>Molecular analyses</u>: Sanger sequencing of pure cultures obtained from cases 8, 9, 11, and 12 all had *Trichophyton* spp. and/or *Arthroderma benhamiae* as the top 3 significant hits. The mixed culture from case 10 had a Sanger sequencing result of *Microascus manginii/Scopulariopsis candida*. Sanger sequencing was attempted on the FFPE from case 6, which was of poor quality but yielded significant results for *Alternaria* sp.

Metagenomic sequencing was attempted for the cultures from cases 9- 12 and the FFPE from cases 1, 5, 6, and 7. Overall, the FFPE samples analyzed by 28S had varying proportions of sequences from the phyla Ascomycota and Basidiomycota (Fig 6A). The class distribution within those orders is shown in Fig 6B. All 28S fungal reads from the pure culture from case 12 belonged to *Trichophyton/Arthroderma benhamiae*. Ninety-five percent of the fungal reads from the mixed culture (case 10) were identified as *Scopulariopsis candida*. The other 5% belonged to *Vishniacozyma victoriae*. The FFPE biopsy of case 7 had equal proportions (37% each) of fungal sequences assigned as *Trichophyton benhamiae* and *Trichophyton mentagrophytes*.

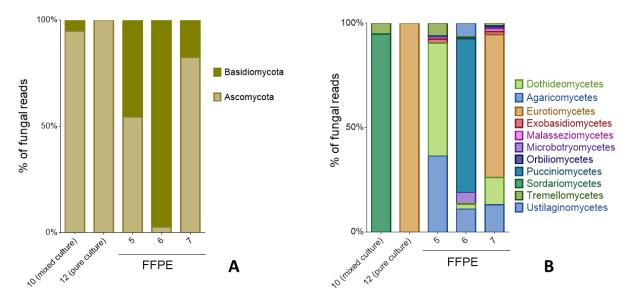

Figure 6. Fungal composition based on phyla (A) and class (B). Taxonomic assignments from 28S metagenomic sequencing of mixed or pure cultures are compared with direct sequencing from formalin fixed paraffin-embedded tissues (FFPE).

Based on ITS metagenomic sequencing, the cultures from cases 9 and 11 both had 51% of fungal sequences identified as *Arthroderma benhamiae*. The FFPE biopsies from cases 1 and 7 had 56% and 46% of fungal sequences also identified as *A. benhamiae*. Case 7 additionally had 3% of fungal reads assigned to *Trichophyton eriotrephon*.

# 4. Discussion

Of the 44 wild or captive porcupine biopsy or necropsy submissions to the NHVDL from 2010-2017, 28 had significant dermatopathy; 12 of these had dermatophyte infection and make up the animals in our report. The primary clinical differential diagnosis was mange, which is commonly reported due to *Sarcoptes scabeie* in NAP, and may also be due to *Notoedres douglasi*.[1,21] With both etiologies, the infection is progressive and often fatal. The degree of hyperkeratosis in the cases we report is comparable to what was noted in the 5 cases of mange diagnosed in the total 44 porcupines submitted to the NHVDL, however the paws and face tend to be more dramatically affected in cases of mange as compared to the main body mass in dermatophytosis. There were no animals wherein both mange and dermatophytosis were identified.

In recent years fungi have become some of the most impactful pathogens of wildlife, with white nose syndrome caused by *Pseudogymnoascus destructans* and chytrid fungus infection (*Batrachochytrium dendrobatidis*) decimating bat and frog populations.[22,23] Dermatophytes are well

described in people and animals, although increased globalization has made certain species of these keratinaophilic fungi emergent or re-emergent in certain locals.[24] Dermatophyte hyphae in domesticated animals are morphologically similar to those noted in our NAP, with fungal hyphae in hair and keratin progressing from septation to form arthrospores.[25,26] The predominant fungal isolate in the cultured cases (8-12) was the dermatophyte Arthroderma benhamiae, which is the teleomorph of Trichophyton mentagrophytes, an obligate parasitic (zoophilic), rodent-adapted (sylvatic) dermatophyte species.[26–28] Trichophyton sp. cannot be identified via Wood's (ultraviolet) lamp, as the fungus does not fluoresce.[25] Trichophyton sp. can be identified from culture by white mold on DTM culture, with production of relatively elongate, blunt-ended macroconidia that have nearly parallel walls, as well as numerous microconidia; this was the morphology observed in cases 8-12 (Fig 5). The arthrospore is produced in tissue to the exclusion of conidia and is thought to be the mode of inter-animal transmission.[25] Trichophyton infections are reported most often in guinea pigs, although other affected animal species include rabbits, hamsters, rats, chinchillas, hedgehogs, and occasionally dogs and cats.[27,29] Trichophyton mentagrophytes that commonly infect animals is broken down into three varieties: T. mentagrophytes var. mentagrophytes, which infects rodents, dogs, horses, guinea pigs, throughout the world;[25,30] T. mentagrophytes var. erinacei, which infects European hedgehogs, dogs, and people in Europe, New Zealand, Chile, and elsewhere; [25,31–33] and T. mentagrophytes var. quinckeanumi, which infects mice, and rarely people in North America, Europe, and Australia.[34,35]

In those cases wherein culture was not performed, next generation sequencing was attempted on genetic material extracted from formalin fixed, paraffin embedded skin samples. This provided a picture of the main fungal species prevalent within the sample as determined by read abundance and gave a picture of the species that co-occurred either as part of the infection or the microbiome of the host. The data generated indicated the presence of DNA from a diverse mixture of fungal species in the phyla Ascomycota (which includes Trichophyton) and Basidiomycota. Taken together the diverse array of classes represented likely indicates that the novel method application we describe is highly sensitive. Because the D1-D2 28S subunit traditionally used for fungal culture identification is a large amplicon that is not ideal for analysis of FFPE specimens, species classification based on ITS sequences provided additional resolution to obtain species-level taxonomic assignments. It is worth noting that in 2 of the 4 FFPE samples with sufficient DNA quantity and quality, metagenomics identified Trichophyton sp. or A. benhamiae. Thus, we have shown that by applying the techniques we outline, nucleic acids of an infected host tissue extracted from an archived FFPE sample can be used to accurately identify the etiologic agent to the species level. Deterioration of the DNA, for example due to prolonged incubation in formalin, is a potential limitation. Further validation of this approach on representative sets of clinical and normal specimens for different animal species is needed.

The genomic material from the fungi identified probably represent commensal organisms / members of the cutaneous microbiome of the animals, as well as organisms found in its immediate environment. Amongst the varied classes represented, *Eurotiomycetes* is of particular importance as it includes *Trychophyton* amongst its many genera of pathogens. There is a prior report of *A. benhamiae* or *T. mentagrophytes* in a family of NAP in a Japanese zoo, and *T. mentagrophytes* was isolated from a South African porcupine, though it is important to note that the South African porcupine is not a closely related species to NAP.[29,60] There is a single case report outlining cutaneous mycosis in an individual NAP due to infection with the yeast-like *Aureobasidium pullulans*.[61] A very recent paper reports a more limited infection with the geophilic (soil-associated) dermatophyte *Microsporum gypseum* in a zoo-housed porcupine.[14]

In contrast to the isolated lesion from the single case of dermatophytosis in a zoo-housed NAP caused by the geophilic *M*. gypseum case, our 12 cases of wild NAP with *T. mentagrophytes* had diffuse distribution.[14] In addition, the mild inflammatory reaction, dramatic hyperkeratosis, and lack of folliculitis in this case are atypical for dermatophytosis in other mammals.[62] The common lesions of dermatophytosis in domestic animals are well-circumscribed and alopecic with variable scaling; histopathology reveals pyogranulomatous folliculitis and furunculosis with occasional kerion formation.[26] The lack of a significant inflammatory response in our cases, and the disseminated and hyperkeratotic lesions could be speculated to be related, in that poor inflammation

may have allowed spread of the infection over wide areas, with the noted hyperkeratosis the hosts' defensive response to the fungus in lieu of an effective immune response. Susceptibility and severity of dermatophytosis is thought to depend on the pathogenicity and species of the fungus in combination with host factors including keratin composition, health status and immune response of the host.[63] In particular the degree of the cell-mediated immune response has alleged import: more host-adapted fungal strains may elicit relatively mild cell-mediated reactions in their primary host.[63]

Transmission of zoophilic strains of dermatophytes occurs by direct contact between animals or with environments contaminated by infected crusts or hairs. Our 12 animals were free-ranging and admitted to wildlife rehabilitation facilities with / due to skin disease and debilitation; infections were not acquired in captivity. NAP are largely solitary animals, and the frequency of contact between animals would generally not be high; however, communal denning behavior as a matter of necessity / desperation is reported in winter months, and seen in increasing incidence with decreasing availability of suitable den sites.[1,64] In a study of nests of *T. mentagrophytes* var. *erinacei* in European hedgehogs, 6 infected nests were found to be inhabited by infected animals, while 4 uninfected nests had uninfected inhabitants.[32] Further, this study found: a) the fungus was stable in dry nest material in the laboratory for at least a year, but stable for less than a week in wet material; and b) that 4 summer nests that were occupied only transiently were not infected.[32] It is our speculation that transmission occurs during winter communal denning in NAP, as is likely in European hedgehogs, and as is speculated to be the case with Sarcoptes scabiei transmission in NAP.[1] Even were this true it is still remarkable that the numerous animals were infected by such genetically similar fungi, suggesting a potential species-wide immunologic susceptibility for this particular pathogen, as in scabies. It is possible that just as with white nose syndrome and chytrid fungus dermatophytosis in NAP may be an emerging infectious disease with potential ties to climate change and anthropogenic effects. Based on the 12 cases we describe, dermatophytosis should be a differential diagnosis for hyperkeratosis and disseminated dermatopathy in wild as well as captive NAP. Our experiences with these cases also suggest that terbinafine or nitraconazole are the most effective treatment options.

**Acknowledgments:** We thank Renee Anderson and Brittany Chilson for their technical support for molecular characterization, Lindsay March for medical record review and data compilation, and Sonja E. Ahlberg for case confirmation and clinical follow-up. Sequencing capacity for this project was funded (FOA PA-13-244) by the Food and Drug Administration's Veterinary Laboratory Investigation and Response Network (FDA Vet-LIRN) under Grant No. 1U18FD005144-03 to LBG.

Author contributions: Conceptualization, David Needle, Robert Gibson, Brian Stevens, Julie Ellis and Laura Goodman; Data curation, Nicholas Hollingshead, Nicholas Marra, Derek Rothenheber and Laura Goodman; Formal analysis, Nicholas Hollingshead, Nicholas Marra and Derek Rothenheber; Funding acquisition, Laura Goodman; Investigation, David Needle, Robert Gibson, Inga Sidor, Nicholas Marra, Derek Rothenheber, Bryce Stanhope, Brian Stevens, Shelley Spanswick, Maureen Murray and Laura Goodman; Methodology, David Needle, Robert Gibson, Nicholas Marra, Derek Rothenheber, Anil Thachil and Bryce Stanhope; Project administration, David Needle and Laura Goodman; Resources, David Needle, Robert Gibson, Anil Thachil, Shelley Spanswick, Maureen Murray and Laura Goodman; Supervision, Anil Thachil and Laura Goodman; Validation, Robert Gibson, Nicholas Marra, Derek Rothenheber and Laura Goodman; Visualization, David Needle, Robert Gibson, Nicholas Hollingshead, Inga Sidor and Nicholas Marra; Writing – original draft, David Needle and Laura Goodman; Writing – review & editing, Robert Gibson, Nicholas Hollingshead, Inga Sidor, Nicholas Marra, Derek Rothenheber, Anil Thachil, Bryce Stanhope, Brian Stevens, Julie Ellis, Shelley Spanswick and Maureen Murray.

Conflicts: The authors declare no conflicts of interest.

### References

- 1. Roze, U. *The North American porcupine*; 2nd ed.; Comstock Pub. Associates/Cornell University Press: Ithaca, NY, 2009; ISBN 0801446465.
- 2. Rector, A.; Tachezy, R.; Van Doorslaer, K.; MacNamara, T.; Burk, R.D.; Sundberg, J.P.; Van Ranst, M. Isolation and cloning of a papillomavirus from a North American porcupine by using multiply primed rolling-circle amplification: the Erethizon dorsatum papillomavirus type 1. *Virology* **2005**, *331*, 449–456.
- 3. Fayyad, A.; Kummerfeld, M.; Davina, I.; Wohlsein, P.; Beineke, A.; Baumgärtner, W.; Puff, C. Fatal Systemic Toxoplasma gondii Infection in a Red Squirrel (Sciurus vulgaris), a Swinhoe's Striped Squirrel (Tamiops swinhoei) and a New World Porcupine (Erethizontidae sp.); 2016; Vol. 154;.
- 4. Choquette, L.P.; Broughton, E.; Gibson, G.G. Schistosomatium douthitti (Cort, 1914) Price, 1929 in a porcupine (Erethizon dorsatum) in eastern Ontario, Canada. *Can. J. Zool.* **1973**, *51*, 1317.
- 5. Kennedy, M.J.; Frelier, P.F. Frenkelia sp. from the Brain of a Porcupine (Erethizon dorsatum) from Alberta, Canada. *J. Wildl. Dis.* **1986**, *22*, 112–114.
- 6. Hamir, A.N.; Rupprecht, C.E. Hepatic Capillariasis ( *Capillaria Hepatica* ) in Porcupines ( *Erethizon Dorsatum* ) in Pennsylvania. *J. Vet. Diagnostic Investig.* **2000**, *12*, 463–465.
- 7. Hamir, A.N.; Olsen, S.; Rupprecht, C.E. Granulomatous orchitis associated with Histoplasma-like organisms in porcupines (Erethizon dorsatum). *Vet. Rec.* **2002**, *150*, 251–2.
- 8. Barigye, R.; Schamber, E.; Newell, T.K.; Dyer, N.W. Hepatic Lipidosis and other Test Findings in Two Captive Adult Porcupines ( *Erethizon Dorsatum* ) Dying from a "Sudden Death Syndrome." *J. Vet. Diagnostic Investig.* **2007**, *19*, 712–716.
- 9. Bosschere, H. De; Roels, S.; Vanopdenbosch, E. Hepatic Lipidosis in a Captive North American Porcupine (Erethizon dorsatum). *Vet. Res. Commun.* **2006**, *30*, 907–910.
- 10. Thompson, A.B.; Glover, G.J.; Postey, R.C.; Sexsmith, J.L.; Hutchison, T.W.S.; Kazacos, K.R. Baylisascaris procyonis encephalitis in Patagonian conures (Cyanoliseus patagonus), crested screamers (Chauna torquata), and a western Canadian porcupine (Erethizon dorsatum epixanthus) in a Manitoba zoo. *Can. Vet. J. = La Rev. Vet. Can.* 2008, 49, 885–8.
- 11. Roug, A.; Clancy, C.S.; Detterich, C.; Van Wettere, A.J. Cerebral Larva Migrans Caused by *Baylisascaris* spp. in a Free-ranging North American Porcupine ( *Erethizon dorsatum* ). *J. Wildl. Dis.* **2016**, *52*, 763–765.
- 12. Cushing, A.C.; Noonan, B.; Gutman, M.R.; Pillai, S.P.S. INTRAUTERINE FETAL DEATH WITH SUBSEQUENT QUILL EXFOLIATION AND DISSEMINATION IN A NORTH AMERICAN PORCUPINE ( *ERETHIZON DORSATUM* ). *J. Zoo Wildl. Med.* **2013**, 44, 1102–1106.
- 13. Takahashi, H.; Takahashi-kyuhachi, H.; Takahashi, Y.; Yarita, K.; Takayama, A.; Inomata, T.; Sano, A.; Nishimura, K.; Kamei, K. An intrafamilial transmission of *Arthroderma benhamiae* in Canadian porcupines ( *Erethizon dorsatum* ) in a Japanese zoo. *Med. Mycol.* **2008**, *46*, 465–473.
- 14. Hackworth, C.E.; Eshar, D.; Nau, M.; Bagladi-Swanson, M.; Andrews, G.A.; Carpenter, J.W. DIAGNOSIS AND SUCCESSFUL TREATMENT OF A POTENTIALLY ZOONOTIC DERMATOPHYTOSIS CAUSED BY MICROSPORUM GYPSEUM IN A ZOO-HOUSED NORTH AMERICAN PORCUPINE (ERETHIZON DORSATUM). J. Zoo Wildl. Med. 2017, 48, 549–553.
- 15. Kurtzman, C.P.; Robnett, C.J. Identification of clinically important ascomycetous yeasts based on nucleotide divergence in the 5' end of the large-subunit (26S) ribosomal DNA gene. *J. Clin. Microbiol.*

1997.

- 16. Altschul, S.F.; Gish, W.; Miller, W.; Myers, E.W.; Lipman, D.J. Basic local alignment search tool. *J. Mol. Biol.* **1990**, 215, 403–410.
- 17. Martin, M. Cutadapt removes adapter sequences from high-throughput sequencing reads. *EMBnet.journal* **2011**.
- 18. Bankevich, A.; Nurk, S.; Antipov, D.; Gurevich, A.A.; Dvorkin, M.; Kulikov, A.S.; Lesin, V.M.; Nikolenko, S.I.; Pham, S.; Prjibelski, A.D.; et al. SPAdes: a new genome assembly algorithm and its applications to single-cell sequencing. *J. Comput. Biol. A J. Comput. Mol. Cell Biol.* **2012**, *19*, 455–477.
- Li, B.; Dewey, C.N. RSEM: Accurate transcript quantification from RNA-seq data with or without a reference genome. In *Bioinformatics: The Impact of Accurate Quantification on Proteomic and Genetic* Analysis and Research; 2014 ISBN 9781482246629.
- 20. Langmead, B.; Salzberg, S.L. Fast gapped-read alignment with Bowtie 2. Nat. Methods 2012.
- 21. Snyder, D.E.; Hamir, A.N.; Hanlon, C.A.; Rupprecht, C.E. Notoedric Acariasis in the Porcupine (Erethizon dorsatum). *J. Wildl. Dis.* **1991**, *27*, 723–726.
- 22. Campana, M.G.; Kurata, N.P.; Foster, J.T.; Helgen, L.E.; Reeder, D.M.; Fleischer, R.C.; Helgen, K.M. White-Nose Syndrome Fungus in a 1918 Bat Specimen from France. *Emerg. Infect. Dis.* **2017**, 23, 1611–1612.
- 23. Rodríguez-Brenes, S.; Rodriguez, D.; Ibáñez, R.; Ryan, M.J. Spread of Amphibian Chytrid Fungus across Lowland Populations of Túngara Frogs in Panamá. *PLoS One* **2016**, *11*, e0155745.
- 24. Farina, C.; Fazii, P.; Imberti, G.; Lombardi, G.; Passera, M.; Andreoni, S.; Italian Association of Clinical Microbiology (AMCLI) Dermatophytes' Study Group; AMCLI Dermatophytes' Study Group Trichphyton violaceum and T. soudanese: re-emerging pathogens in Italy, 2005-2013. *New Microbiol*. 2015, 38, 409–15.
- 25. Markey, B.; Leonard, F.; Archambault, M.; Cullinane, A.; Maguire, D. Mycology. In *Clinical Veterinary Microbiology*; Mosby, Elsevier: New York, 2013; pp. 450–480 ISBN 9780723432371.
- 26. Mauldin, E.A.; Peters-Kennedy, J. Dermatophytosis. In *Jubb, Kennedy and Palmer's Pathology of Doemstic Animals*; Maxie, M.G., Ed.; Elsevier: St. Louis, MO, 2016; pp. 649–653 ISBN 978-0-7020-5322-1.
- 27. Nenoff, P.; Uhrlaß, S.; Krüger, C.; Erhard, M.; Hipler, U.-C.; Seyfarth, F.; Herrmann, J.; Wetzig, T.; Schroedl, W.; Gräser, Y.; et al. Trichophyton species of Arthroderma benhamiae a new infectious agent in dermatology. *J Dtsch Dermatol Ges* **2014**, *12*, 571–581.
- 28. Nenoff, P.; Herrmann, J.; Gräser, Y. Trichophyton mentagrophytes sive interdigitale? A dermatophyte in the course of time. *J. Ger. Soc. Dermatology* **2007**, *5*, 198–202.
- 29. Takahashi, H.; Takahashi-Kyuhachi, H.; Takahashi, Y.; Yarita, K.; Takayama, A.; Inomata, T.; Sano, A.; Nishimura, K.; Kamei, K. An intrafamilial transmission of Arthroderma benhamiae in Canadian porcupines (Erethizon dorsatum) in a Japanese zoo. *Med Mycol* **2008**, *46*, 465–473.
- 30. Constantin, M.; Dracea, O.N.; Marinescu, B.; Coman, C.; Codita, I. Dermatophytosis caused by Tricophyton mentagrophytes var. mentagrophytes in guinea pigs. / Dermatofitoza produsa de tricophyton mentagrophytes var. mentagrophytes la cobai. *Rev. Româna Med. Vet.* **2010**, *20*, 106–110.
- 31. Quaife, R. a Human infection due to the hedgehog fungus, Trichophyton mentagrophytes var. erinacei. *J. Clin. Pathol.* **1966**, *19*, 177–8.

- 32. English, M.P.; Morris, P. Trichophyton mentagrophytes var. erinacei in hedgehog nests. *Med. Mycol.* **1969**, *7*, 118–121.
- 33. Rhee, D.Y.; Kim, M.S.; Chang, S.E.; Lee, M.W.; Choi, J.H.; Moon, K.C.; Koh, J.K.; Choi, J.S. A case of tinea manuum caused by Trichophyton mentagrophytes var. erinacei: The first isolation in Korea. *Mycoses* **2009**, *52*, 287–290.
- 34. Bilek, J.; Baranova, Z.; Kozak, M.; Fialkovicova, M.; Weissova, T.; Sesztakova, E. Trichophyton mentagrophytes var. quinckeanum as a cause of zoophilic dermatomycosis in a human family. *Bratisl. Lek. Listy* **2005**, *106*, 383–5.
- 35. Beguin, H.; Pyck, N.; Hendrickx, M.; Planard, C.; Stubbe, D.; Detandt, M. The taxonomic status of Trichophyton quinckeanum and T. interdigitale revisited: a multigene phylogenetic approach. *Med. Mycol.* **2012**, *50*, 871–82.
- 36. Ohm, R.A.; Feau, N.; Henrissat, B.; Schoch, C.L.; Horwitz, B.A.; Barry, K.W.; Condon, B.J.; Copeland, A.C.; Dhillon, B.; Glaser, F.; et al. Diverse Lifestyles and Strategies of Plant Pathogenesis Encoded in the Genomes of Eighteen Dothideomycetes Fungi. PLoS Pathog. 2012, 8, e1003037.
- 37. Tsang, C.-C.; Chan, J.F.W.; Trendell-Smith, N.J.; Ngan, A.H.Y.; Ling, I.W.H.; Lau, S.K.P.; Woo, P.C.Y. Subcutaneous phaeohyphomycosis in a patient with IgG4-related sclerosing disease caused by a novel ascomycete, Hongkongmyces pedis gen. et sp. nov.: first report of human infection associated with the family Lindgomycetaceae. *Med. Mycol.* **2014**, *52*, 736–747.
- 38. Sandoval-Denis, M.; Gené, J.; Sutton, D.A.; Wiederhold, N.P.; Cano-Lira, J.F.; Guarro, J. New species of <I&gt;Cladosporium&lt;/I&gt; associated with human and animal infections. *Persoonia Mol. Phylogeny Evol. Fungi* **2016**, *36*, 281–298.
- 39. Vargas-del-Rlo, L.M.; Montoya, S.; Sepulveda-Arias, J.C. Preserving and Maintaining Culinary-Medicinal Royal Sun Mushroom, Agaricus brasiliensis (Agaricomycetes), in Sterile Distilled Water. *Int. J. Med. Mushrooms* **2017**, *19*, 467–475.
- 40. Ishimoto, Y.; Ishibashi, K.-I.; Yamanaka, D.; Adachi, Y.; Ito, H.; Igami, K.; Miyazaki, T.; Ohno, N. Protection against Gut Inflammation and Sepsis in Mice by the Autodigested Product of the Lingzhi Medicinal Mushroom, Ganoderma lingzhi (Agaricomycetes). *Int. J. Med. Mushrooms* **2018**, *20*, 809–823.
- 41. Wang, G.; Zhang, X.; Maier, S.E.; Zhang, L.; Maier, R.J. In Vitro and In Vivo Inhibition of Helicobacter pylori by Ethanolic Extracts of Lion's Mane Medicinal Mushroom, Hericium erinaceus (Agaricomycetes). *Int. J. Med. Mushrooms* **2019**, *21*, 1–11.
- 42. Maxfield-Taylor, S.A.; Mujic, A.B.; Rao, S. First Detection of the Larval Chalkbrood Disease Pathogen Ascosphaera apis (Ascomycota: Eurotiomycetes: Ascosphaerales) in Adult Bumble Bees. *PLoS One* **2015**, *10*, e0124868.
- 43. Stchigel, A.M.; Sutton, D.A.; Cano-Lira, J.F.; Cabañes, F.J.; Abarca, L.; Tintelnot, K.; Wickes, B.L.; García, D.; Guarro, J. Phylogeny of chrysosporia infecting reptiles: proposal of the new family <I&gt;Nannizziopsiaceae&lt;/I&gt; and five new species. *Persoonia Mol. Phylogeny Evol. Fungi* 2013, 31, 86–100.
- 44. Valim, C.X.R.; Basso, L.R.; dos Reis Almeida, F.B.; Reis, T.F.; Damásio, A.R.L.; Arruda, L.K.; Martinez, R.; Roque-Barreira, M.C.; Oliver, C.; Jamur, M.C.; et al. Characterization of PbPga1, an Antigenic GPI-Protein in the Pathogenic Fungus Paracoccidioides brasiliensis. *PLoS One* 2012, 7, e44792.

- 45. Nimal Punyasiri, P.A.; Tanner, G.J.; Abeysinghe, I.S.B.; Kumar, V.; Campbell, P.M.; Pradeepa, N.H.L. Exobasidium vexans infection of Camellia sinensis increased 2,3-cis isomerisation and gallate esterification of proanthocyanidins. *Phytochemistry* 2004, 65, 2987–2994.
- 46. Wang, Q.-M.; Theelen, B.; Groenewald, M.; Bai, F.-Y.; Boekhout, T. Moniliellomycetes and Malasseziomycetes, two new classes in Ustilaginomycotina. *Persoonia* **2014**, 33, 41–7.
- 47. Golubev, W.I.; Scorzetti, G. Rhodotorula rosulata sp. nov., Rhodotorula silvestris sp. nov. and Rhodotorula straminea sp. nov., novel myo-inositol-assimilating yeast species in the Microbotryomycetes. *Int. J. Syst. Evol. Microbiol.* **2010**, *60*, 2501–2506.
- 48. Urbina, H.; Aime, M.C. A closer look at Sporidiobolales: Ubiquitous microbial community members of plant and food biospheres. *Mycologia* 110, 79–92.
- 49. Karst, J.; Piculell, B.; Brigham, C.; Booth, M.; Hoeksema, J.D. Fungal communities in soils along a vegetative ecotone. *Mycologia* **2013**, *105*, 61–70.
- 50. Henk, D.A.; Vilgalys, R. Molecular phylogeny suggests a single origin of insect symbiosis in the Pucciniomycetes with support for some relationships within the genus Septobasidium. *Am. J. Bot.* **2007**, *94*, 1515–1526.
- 51. Nazareno, E.S.; Li, F.; Smith, M.; Park, R.F.; Kianian, S.F.; Figueroa, M. Puccinia coronata f. sp. avenae: a threat to global oat production. *Mol. Plant Pathol.* **2018**, *19*, 1047–1060.
- 52. Teixeira, M.M.; de Almeida, L.G.; Kubitschek-Barreira, P.; Alves, F.L.; Kioshima, É.S.; Abadio, A.K.; Fernandes, L.; Derengowski, L.S.; Ferreira, K.S.; Souza, R.C.; et al. Comparative genomics of the major fungal agents of human and animal Sporotrichosis: Sporothrix schenckii and Sporothrix brasiliensis. *BMC Genomics* **2014**, *15*, 943.
- 53. Wong, S.S.Y.; Ngan, A.H.Y.; Riggs, C.M.; Teng, J.L.L.; Choi, G.K.Y.; Poon, R.W.S.; Hui, J.J.Y.; Low, F.J.; Luk, A.; Yuen, K.-Y. Brittle tail syndrome is an emerging infection in horses caused by a keratinolytic fungus Equicapillimyces hongkongensis gen. nov., sp. nov. *Vet. Microbiol.* **2012**, *155*, 399–408.
- 54. Řehulka, J.; Kubátová, A.; Hubka, V. *Cephalotheca sulfurea* (Ascomycota, Sordariomycetes), a new fungal pathogen of the farmed rainbow trout *Oncorhynchus mykiss*. *J. Fish Dis.* **2016**, *39*, 1413–1419.
- 55. Wrzosek, M.; Dubiel, G.; Gorczak, M.; Pawłowska, J.; Tischer, M.; Bałazy, S. New insights on the phylogeny and biology of the fungal ant pathogen Aegeritella. *J. Invertebr. Pathol.* **2016**, *133*, 1–7.
- 56. Yurkov, A.M.; Kurtzman, C.P. Three new species of Tremellomycetes isolated from maize and northern wild rice. *FEMS Yeast Res.* **2019**, *19*.
- 57. Gusman, J.K.; Lin, C.-Y.; Shih, Y.-C. The optimum submerged culture condition of the culinary-medicinal white jelly mushroom (Tremellomycetes) and its antioxidant properties. *Int. J. Med. Mushrooms* **2014**, *16*, 293–302.
- 58. Khan, Z.U.; Ahmad, S.; Hagen, F.; Fell, J.W.; Kowshik, T.; Chandy, R.; Boekhout, T. Cryptococcus randhawai sp. nov., a novel anamorphic basidiomycetous yeast isolated from tree trunk hollow of Ficus religiosa (peepal tree) from New Delhi, India. *Antonie Van Leeuwenhoek* **2010**, *97*, 253–259.
- 59. Basse, C.W.; Steinberg, G. Ustilago maydis, model system for analysis of the molecular basis of fungal pathogenicity. *Mol. Plant Pathol.* **2004**, *5*, 83–92.
- 60. Marais, V.; Olivier, D.L. Isolation of Trichophyton mentagrophytes from a porcupine. *Sabouraudia J. Med. Vet. Mycol.* **1965**, *4*, 49–52.

- 61. Salkin, I.F.; Gordon, M.A.; Stone, W.B. Cutaneous infection of a porcupine (Erethizon dorsatum) by Aureobasidium pullulans. *Sabouraudia* **1976**, *14*, 47–49.
- 62. Mauldin, E.A.; Peters-Kenedy, J. Fungal Diseases of Skin. In *Jubb, Kennedy & Palmer's Pathology of Domestic Animals*; Maxie, M.G., Ed.; Elsevier: St. Louis, 2016; pp. 649–653 ISBN 978-0-7020-5317-7.
- 63. Chermette, R.; Ferreiro, L.; Guillot, J. Dermatophytoses in animals. *Mycopathologia* **2008**, *166*, 385–405.
- 64. North American Porcupine. In *The Smithsonian Book of North American Mammals*; Wilson, D.E., Ruff, S., Eds.; Smithsonian Institution Press: Washington DC, 1999; pp. 671–673 ISBN 1-56098-845-2.